Appendix



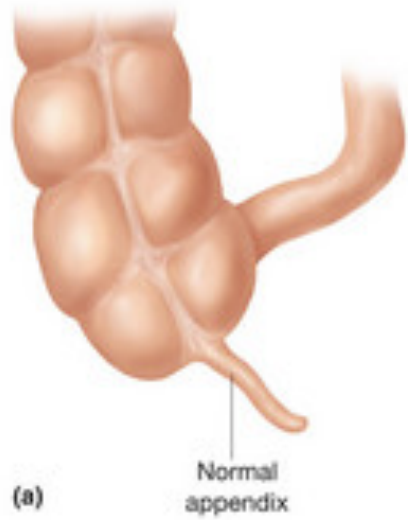

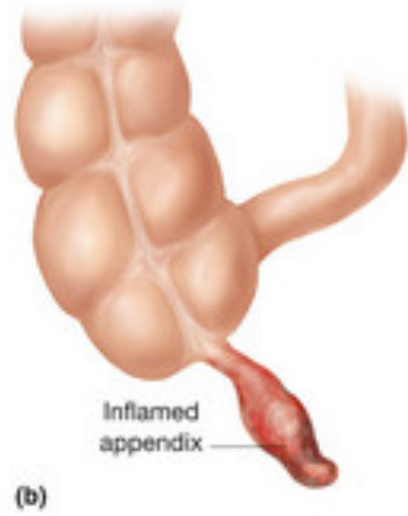

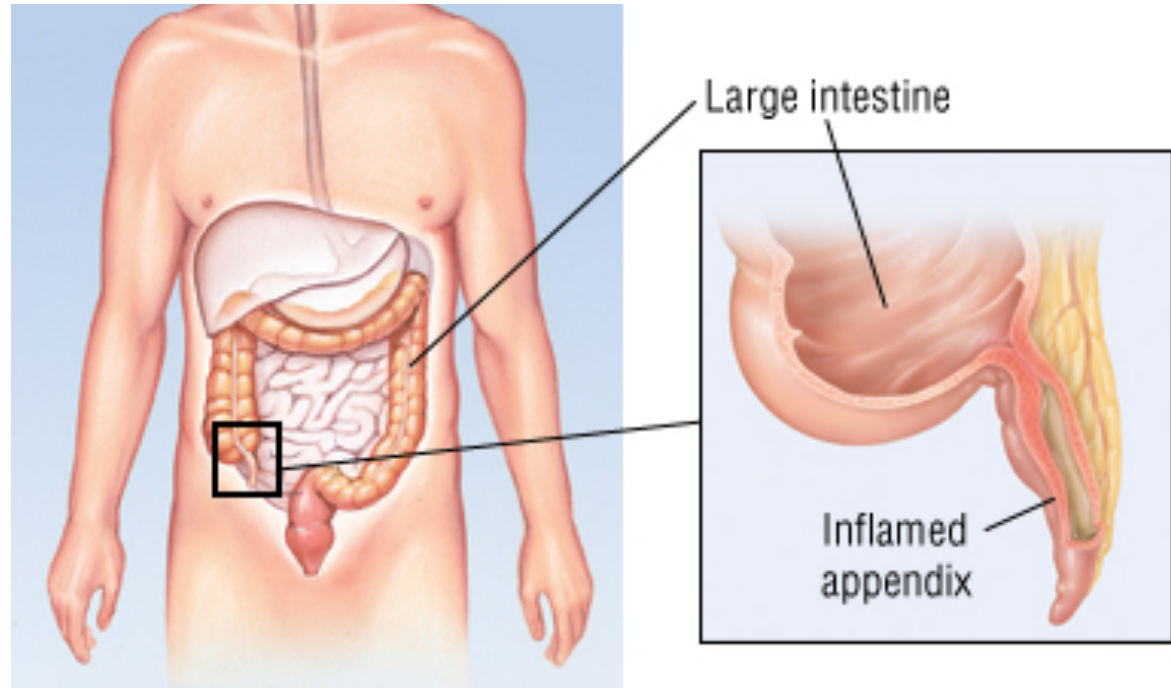

Wisdom teeth



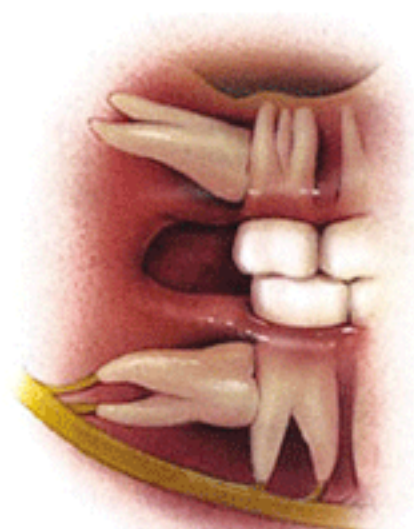

Horizontal impaction



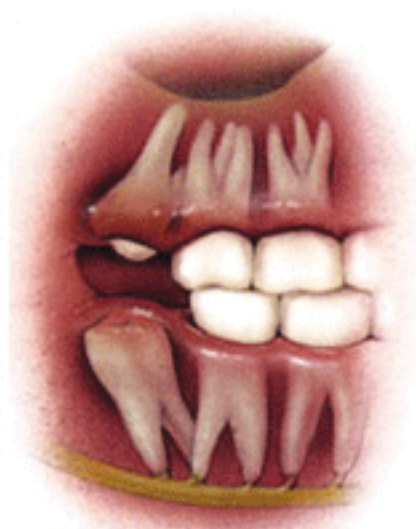

Distoangular impaction



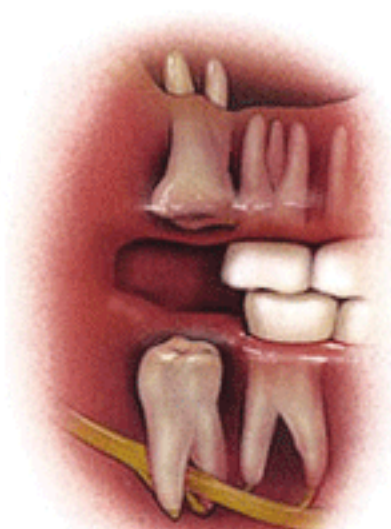

Vertical impaction



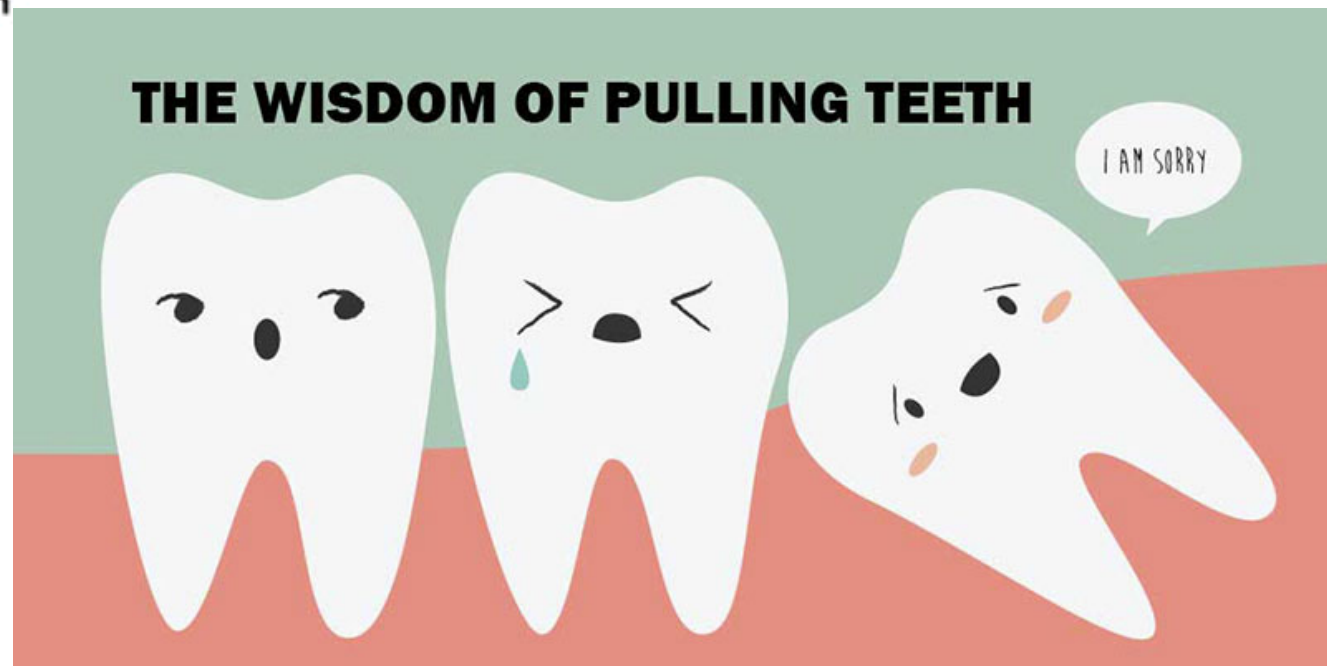

Sinus infections



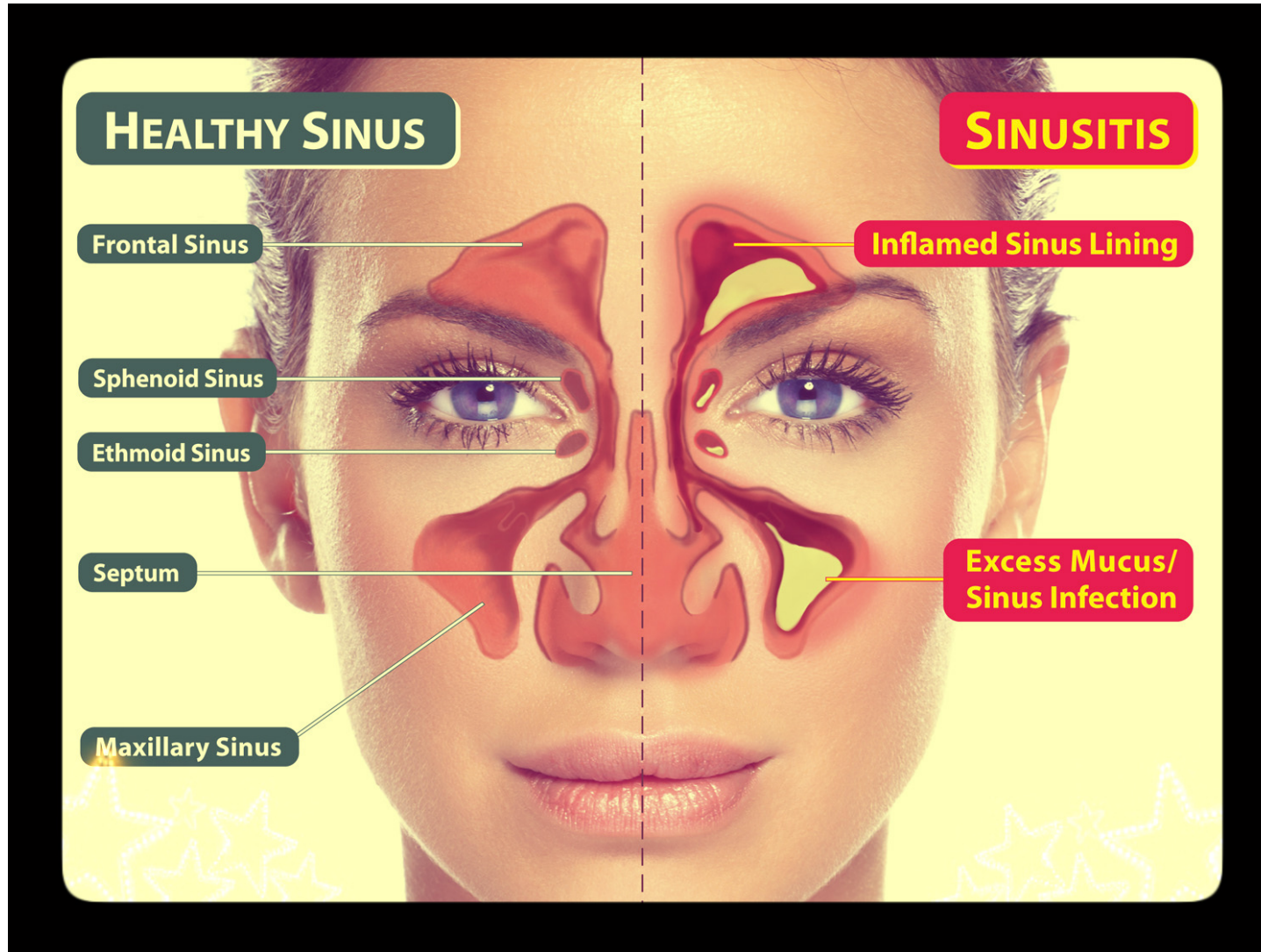

Wiggling ear muscles



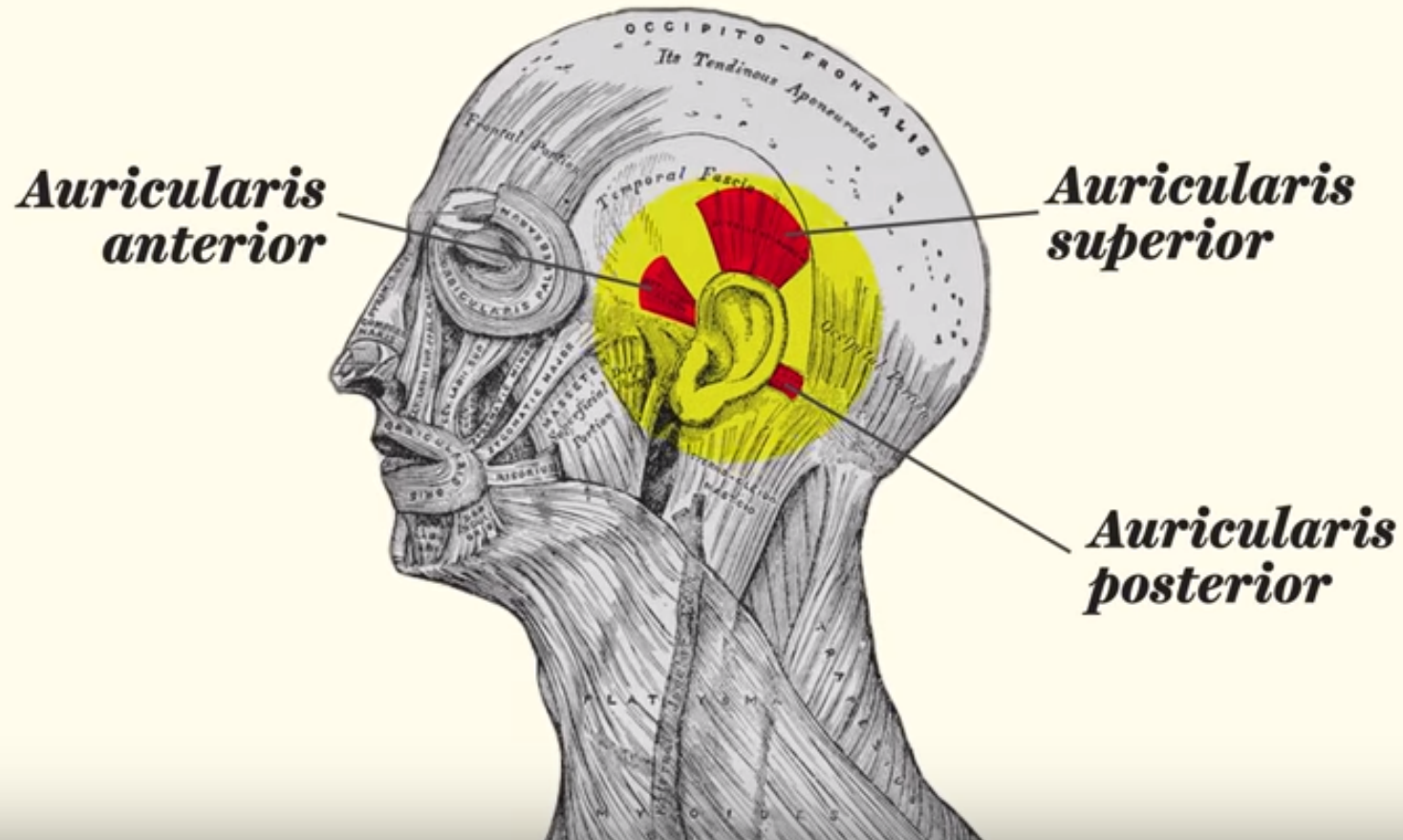

Darwin's point



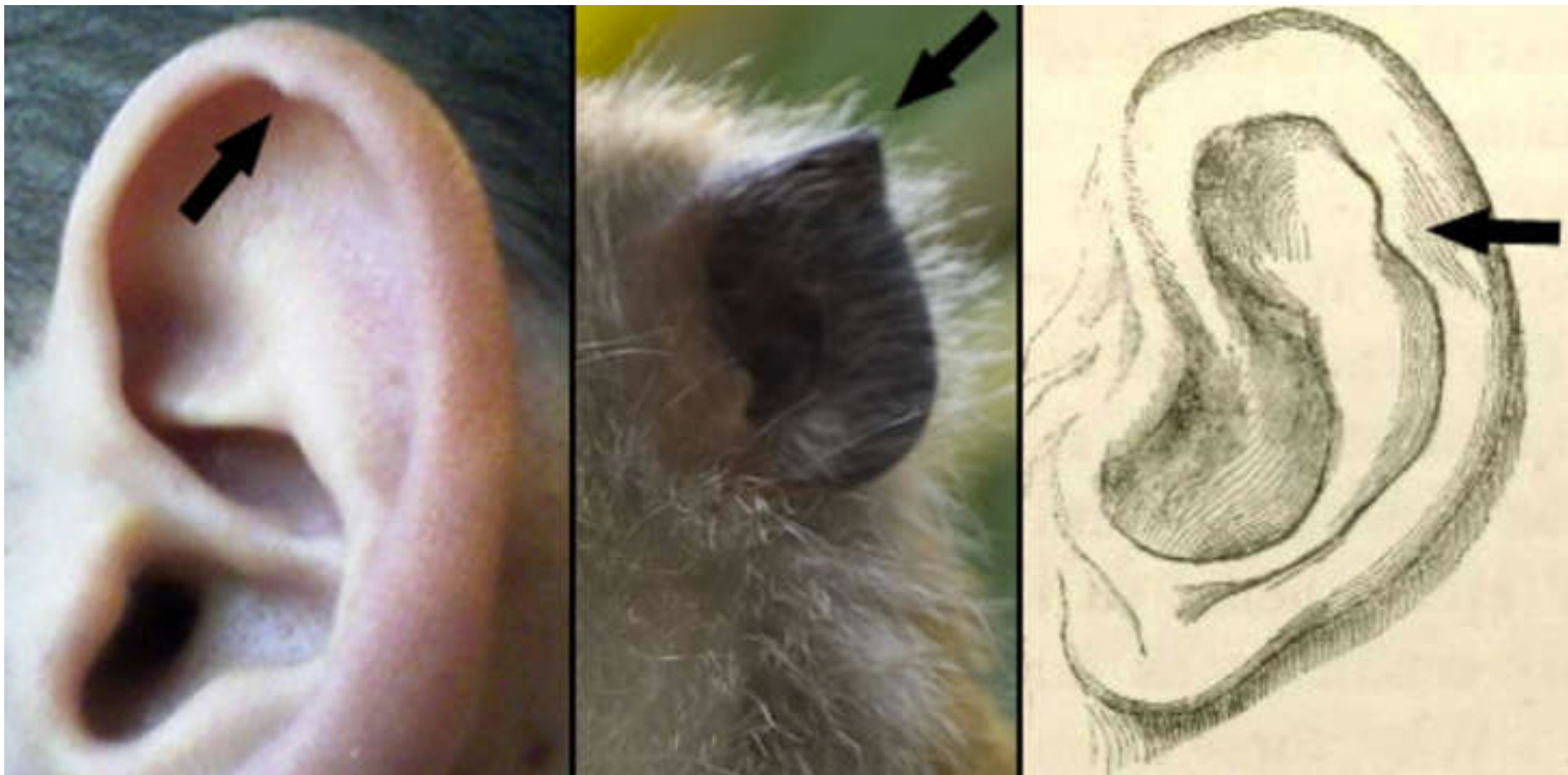

Goosebumps

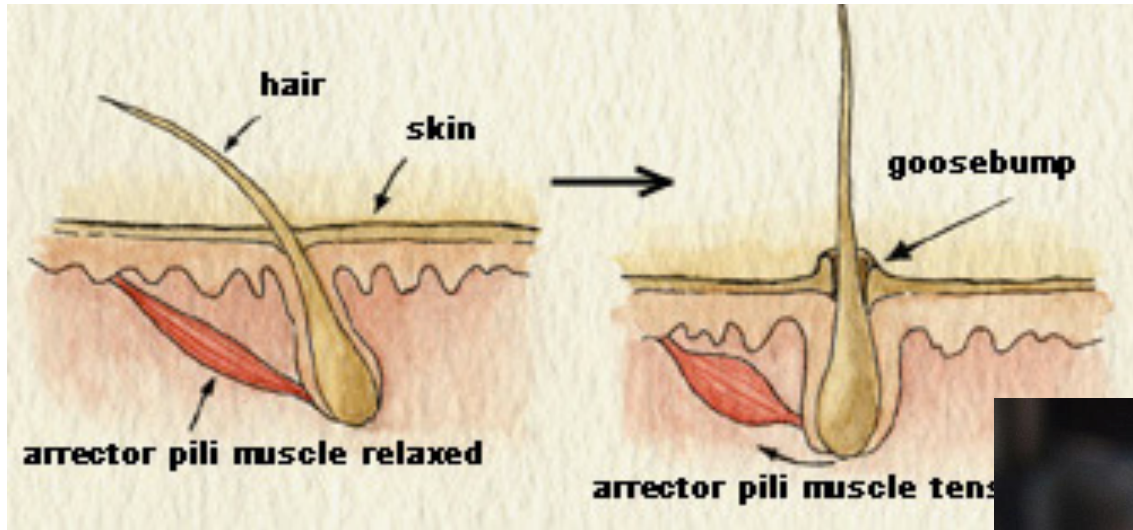

Tonsils



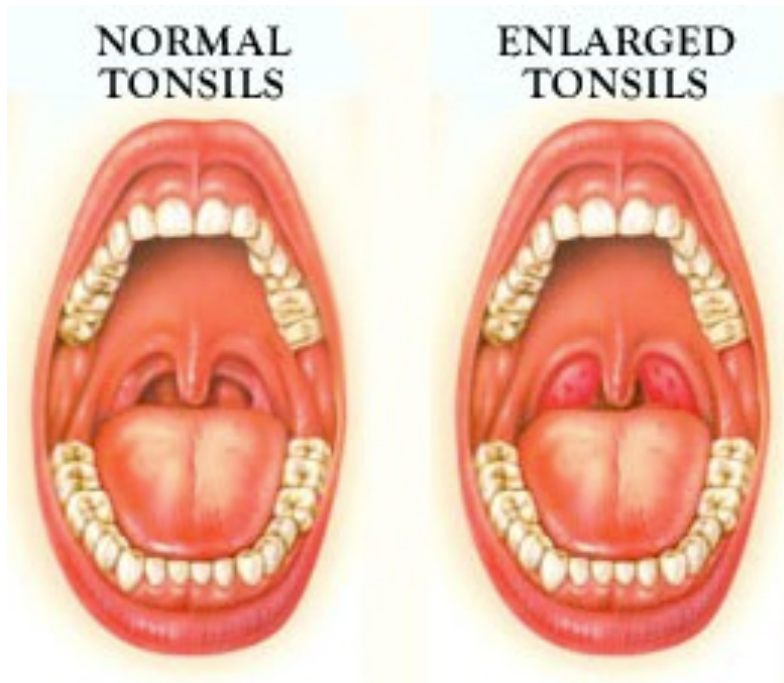

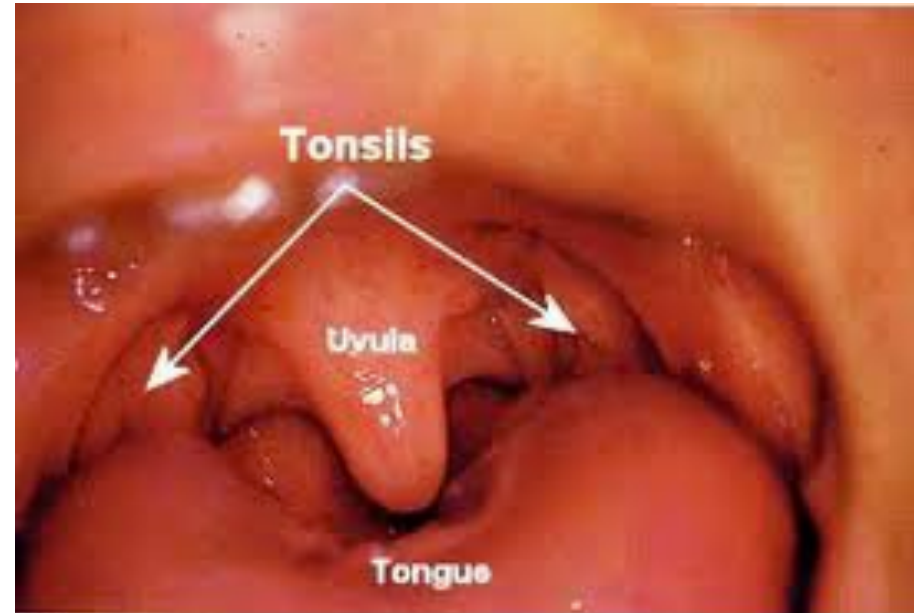

Normal Tonsils

Plica semilunaris



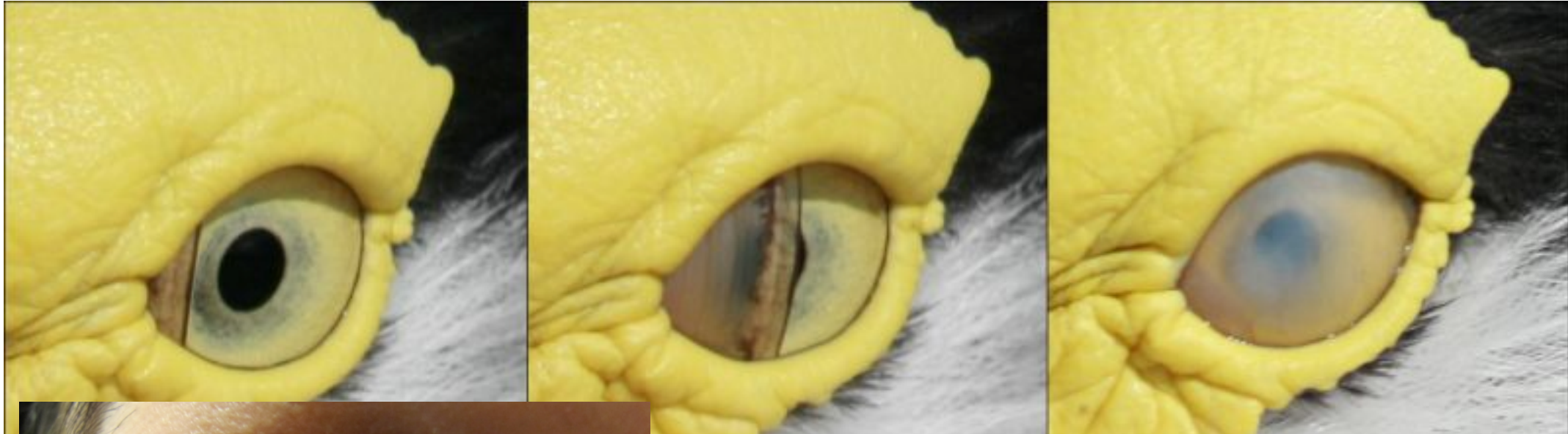

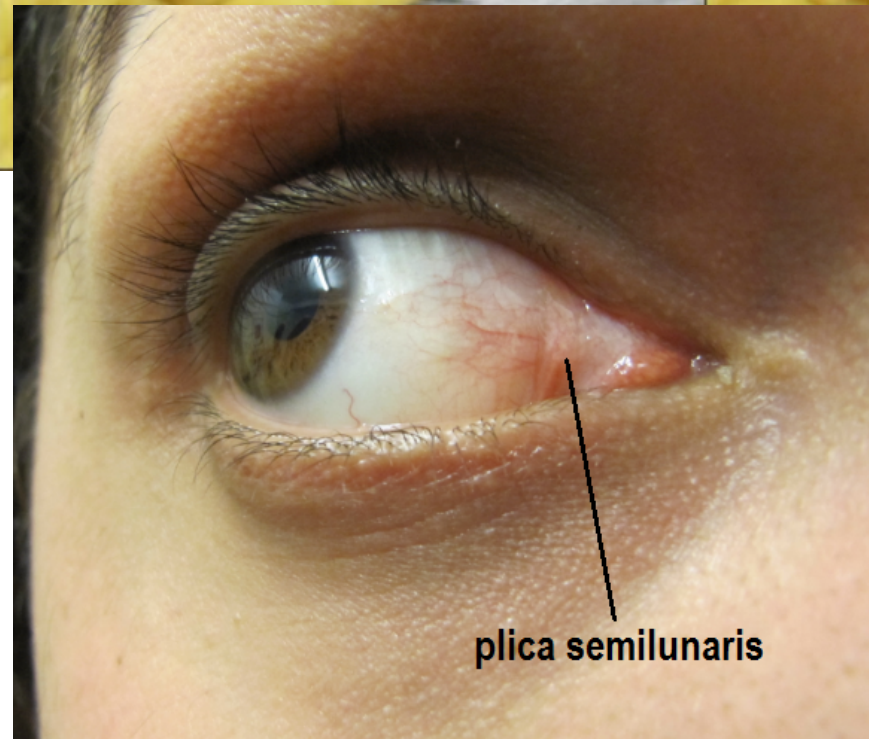

Nictitating membrane

Plica semilunaris

